

BASICS OF NEUROBIOLOGY

SPINAL CORD

ZSOLT LIPOSITS

Basics of Neurobiology: Spinal cord

GROSS FEATURES

THE SPINAL CORD IS A CYLINDRICAL STRUCTURE SLIGHTLY FLATTENED DORSO-VENTRALLY

THE SPINAL CORD IS IN CONTINUITY WITH THE BRAIN AND DEVELOPMENTALLY IT DERIVES FROM THE CAUDAL PART OF THE NEURAL TUBE

THE SPINAL CORD IS LOCATED IN THE ^{geninc-scolona} VERTEBRAL CANAL AND IT IS SURROUNDED BY VERTEBRAE. THE VERTEBRAL COLUMN IS COMPOSED OF BONES, CARTILAGE ^{nonc} AND MEMBRANOUS STRUCTURES AND GIVES HIGH-LEVEL PHYSICAL PROTECTION FOR THE SPINAL CORD WHICH HAS A SOFT AND VULNERABLE HISTOLOGICAL TEXTURE

THE SPINAL CORD IS ENCLOSED BY THE ^{agghantys} MENINGES, BOTH THE ^{bering ogghunsk} PACHYMEINIX AND THE LEPTOMENIX TAKE PART IN ITS ENSHEATING

THE ^{geninc-cerebri plyedil} CEREBROSPINAL FLUID ^{colaggy ogghunsk} CIRCULATING IN THE ^{anachnoid hantys althitir} SUBARACHNOID SPACE ALSO SURROUNDS THE SPINAL CORD AND CONTRIBUTES TO ITS PROTECTION

THE SPINAL CORD IS SHORTER THAN THE VERTEBRAL CANAL, THEREFORE, IN ADULTS THE CORD ENDS AT THE LEVEL OF UPPER LUMBAR VERTEBRAE (L1-L2)

FRACTURE OF THE VERTEBRAL COLUMN MIGHT SEVERELY DAMAGE THE CORD

Basics of Neurobiology: Spinal cord

MRI IMAGING OF THE SPINAL CORD



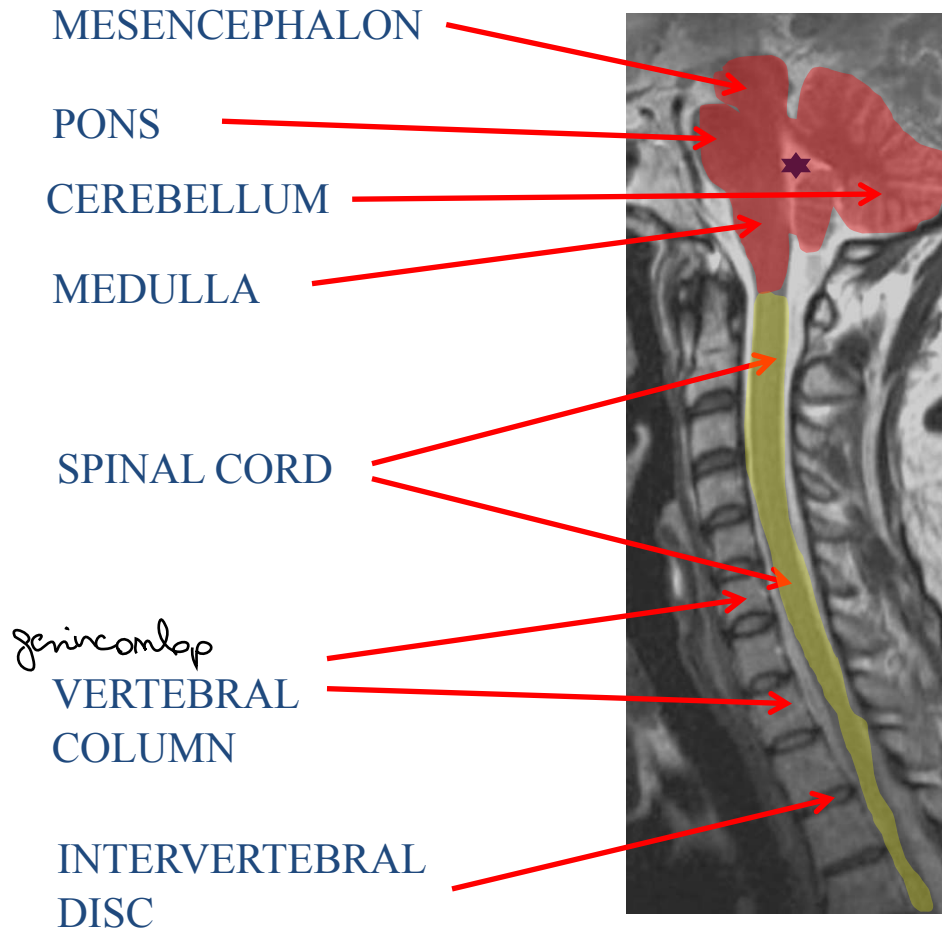

MEDIAN-SAGITTAL MRI IMAGE SHOWS THE BRAIN STEM (HIGHLIGHTED IN RED) AND THE SPINAL CORD (HIGHLIGHTED IN GREEN).

THE CONSTITUENTS OF THE BRAIN STEM ARE DISCERNABLE, THE 4TH CEREBRAL VENTRICLE IS VISIBLE (ASTERISK)

NOTE THE VERTEBRAL COLUMN CONTAINING THE SPINAL CORD

THE INDIVIDUAL VERTEBRAE ARE SEPARATED BY INTERVERTEBRAL DISCS

Basics of Neurobiology: Spinal cord

SPINAL MENINGES

THE PACHIMENINX IS FORMED BY THE DURA MATER. IN CASE OF THE SPINAL CORD, THE DURAL SAC HAS TWO LAYERS THAT DEFINE THE EPIDURAL SPACE. THE INJECTION OF LOCAL ANESTHETICS INTO THE EPIDURAL SPACE CAN PRODUCE A POWERFUL PARAVERTEBRAL BLOCKADE OF NEURAL TRANSMISSION AND CAUSE ANALGESIA. THE ARACHNOID AND THE PIA MATER FORM THE INNER ENVELOPES. THEY ESTABLISH THE LIQUOR-FILLED SUBARACHNOID SPACE.

THE INNERMOST PIA MATER SMOOTHLY AND TIGHTLY COVERS THE ENTIRE SURFACE OF THE SPINAL CORD. ARISING FROM THIS MEMBRANE ONE CAN FIND SERRATED LIGAMENTS ON BOTH SIDES OF THE SPINAL CORD THAT ATTACH THE CORD TO THE DURA MATER. ACTUALLY, THE SPINAL CORD IS SUSPENDED AND FLOATS IN THE CSF.

CAUDAL TO TERMINATION OF THE SPINAL CORD, THE MENINGES SURROUND THE BUNDLES OF THE DORSAL AND VENTRAL ROOTS (CAUDA EQUINA) OF LUMBO-SACRAL SEGMENTS. THIS IS THE PREFERRED LOCUS OF LUMBAR PUNCTURE.

Basics of Neurobiology: Spinal cord

SPINAL SEGMENTS



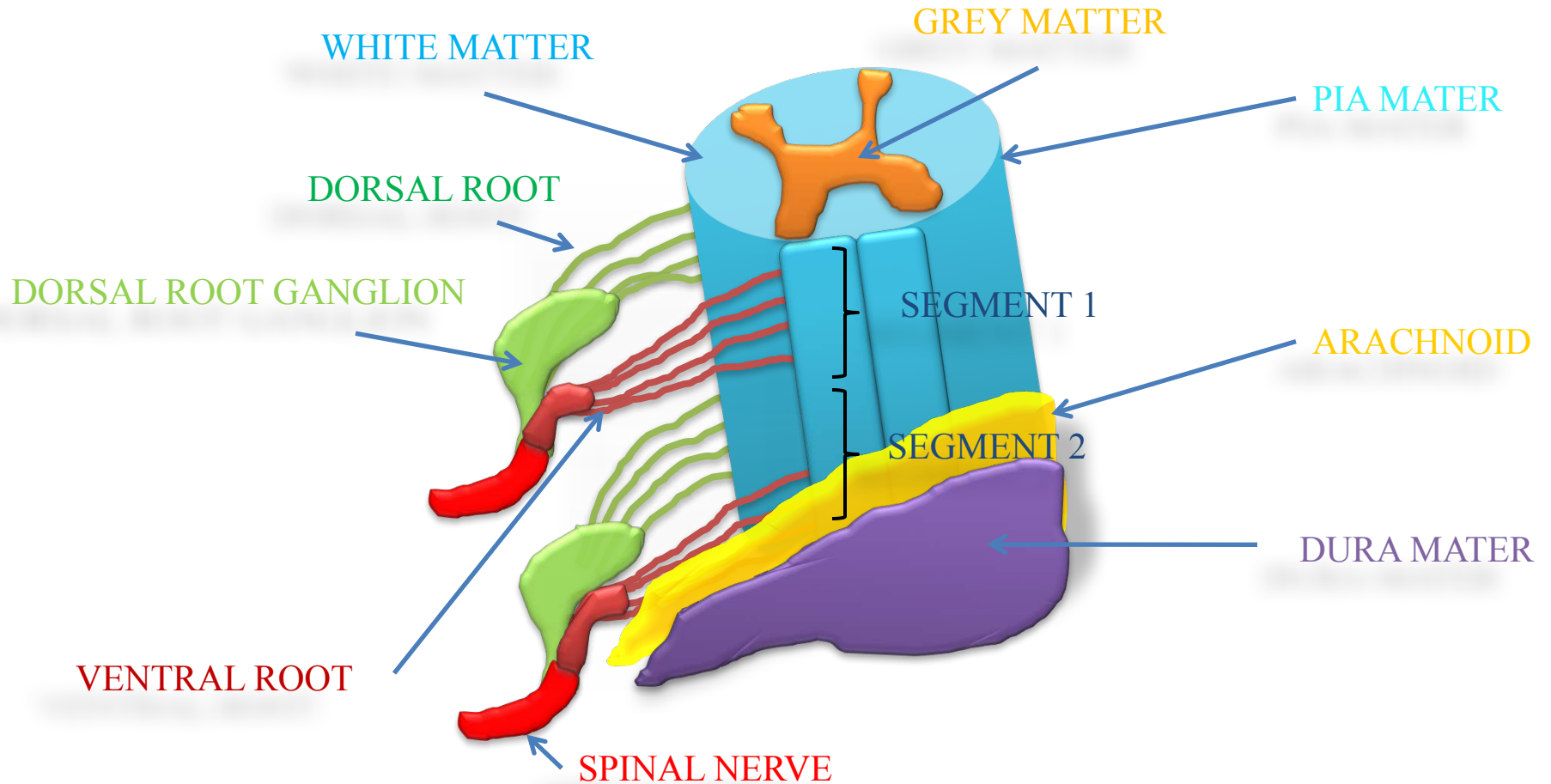

Basics of Neurobiology: Spinal cord

SPINAL SEGMENTS

THE GREY MATTER IS LOCATED CENTRALLY WITHIN THE SPINAL CORD. IT IS BUTTERFLY-SHAPED AND COMPOSED OF NEURONS AND GLIAL CELLS

THE WHITE MATTER HAS A PERIPHERAL LOCATION SURROUNDING THE GRAY MATTER. IT CONSISTS OF FIBER BUNDLES, SO-CALLED TRACTS AND GLIAL CELLS

(IN TERMS OF GROSS ANATOMY, THE GRAY AND WHITE MATTER CONSTITUENTS OF THE SPINAL CORD ARE NOT SEGMENTED, BOTH ESTABLISH COLUMNAR, CONTINUOUS ORGANIZATIONS *Anatomisch a gesamte neu. Organisation, haben ansp. is. + gl. + w. m.*)

THE INCOMING SENSORY FIBERS AND THE OUTGOING MOTOR AXONS DEFINE PARTICULAR REGIONS OF THE SPINAL CORD CALLED SEGMENTS THESE ARE 1-3 cm HIGH DIVISIONS OF THE CORD

THERE ARE 31 SEGMENTS: 8 CERVICAL, 12 THORACIC, 5 LUMBAR, 5 SACRAL AND 1 COCCYGEAL

THE DORSAL ROOT AND ITS GANGLION CONVEY SENSORY INFORMATION

THE FIBERS OF THE VENTRAL ROOT EXECUTE MOTOR COMMANDS

THE DORSAL AND VENTRAL ROOTS JOIN AND FORM THE SPINAL NERVE THAT AFTER A SHORT JOURNEY SPLITS INTO VENTRAL AND DORSAL RAMI

~ idyl. h. st. g.

Basics of Neurobiology: Spinal cord

SEGMENTAL INNERVATION OF THE SKIN



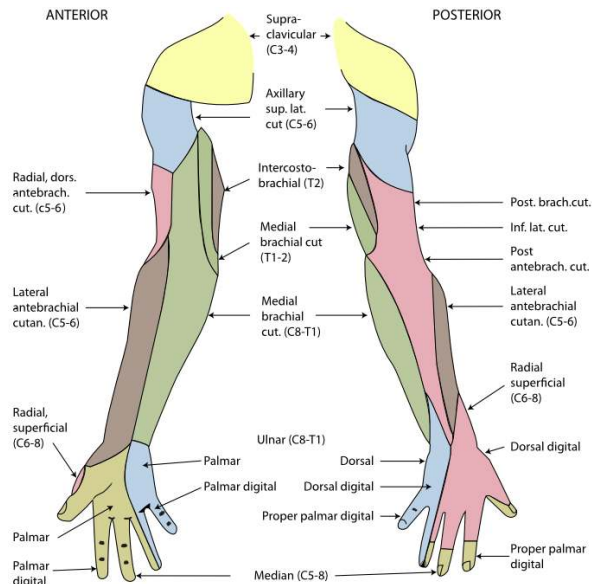

DERMATOMES OF THE UPPER LIMB

THE SENSORY COMPONENTS OF A GIVEN PAIR OF SPINAL NERVES INNERVATE WELL-DEFINED AND SHAPED SEGMENTED REGIONS OF THE SKIN CALLED DERMATOMES

IN GENERAL, THE INNERVATION OF THE SKIN FOLLOWS THE SEGMENTAL MOTOR NERVE SUPPLY TO THE UNDERLYING MUSCLES

THE DERMATOMES ALTHOUGH SEEM TO OVERLAP

EXAMINATION OF THE DERMATOMES GIVES A VALUABLE INFORMATION FOR THE PHYSICIAN BY REFLECTING THE INTEGRITY AND ACTUAL OPERATION OF GIVEN SEGMENTS OF THE SPINAL CORD

THE ILLUSTRATION ON THE LEFT SIDE DEPICTS THE DERMATOMES OF THE UPPER LIMB WITH NAMES OF THE CORRESPONDING NERVES AND SEGMENTS

Basics of Neurobiology: Spinal cord

INNERVATION OF MUSCLES. ELECTROMYOGRAM

SKELETAL MUSCLES OF THE BODY DEVELOP PREDOMINANTLY FROM MYOTOMES THAT ARE DERIVATIVES OF THE MESODERM LAYER. MYOTOMES PROVIDE MYOGENIC CELLS THAT GENERATE THE MUSCLES

THE MYOTOMES ARE SEGMENTED STRUCTURES. ACCORDINGLY, MUSCLES DEVELOPING FROM GIVEN SEGMENTS ARE INNERVATED BY SOMATIC MOTONEURONS DEVELOPING IN THE VENTRAL HORN OF THE SPINAL CORD OF THE SAME SEGMENTS. THESE NEUROMUSCULAR CONNECTIONS ARE ESTABLISHED EARLY. AS MUSCLES MIGRATE TO THEIR FINAL DESTINATION THEY PULL THE MOTONEURON AXONS WITH THEMSELVES

THE FUNCTION OF THE MUSCLES AND THEIR INNERVATING NERVES CAN BE EXAMINED BY ELECTROMYOGRAPHY (EMG). EMG IS PERFORMED USING INSTRUMENT CALLED ELECTROMYOGRAPH, TO PRODUCE A RECORD CALLED AN ELECTROMYOGRAM. THE ELECTROMYOGRAPH DETECTS THE ELECTRICAL POTENTIAL GENERATED BY THE MUSCLE WHEN IT IS ACTIVE



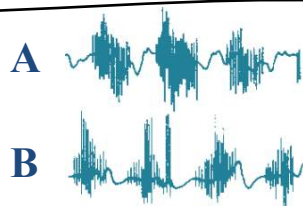

ELECTROMYOGRAMS OF ANTAGONIST FLEXOR (A) AND EXTENSOR (B) MUSCLES RECORDED DURING ALTERNATING FLEXIONS AND EXTENSION OF THE ARM

Basics of Neurobiology: Spinal cord

SEGMENTAL DIFFERENCES WITHIN THE SPINAL CORD



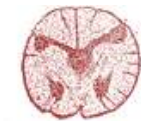

C.1.



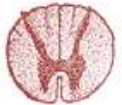

C.2.



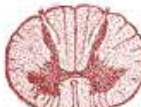

C.5.



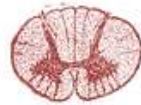

C.8.



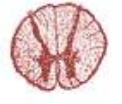

Th.2.



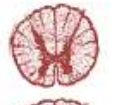

Th.8.



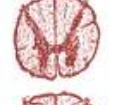

Th.12.



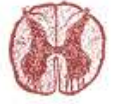

L.3.



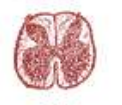

S.2.



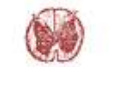

Coc.

THE RATIO OF WHITE/GREY MATTER VOLUME CHANGES ACCORDING TO THE CRANIO-CAUDAL POSITION OF THE SEGMENT. CRANIALY, THE CERVICAL SEGMENTS ARE LARGER WITH MUCH MORE WHITE MATTER IN THEM IN COMPARISON WITH CAUDAL, SACRAL SEGMENTS

THE SPINAL CORD SHOWS TWO ENLARGEMENTS

THE CERVICAL ENLARGEMENT INCLUDES SEGMENTS C5-T1 THESE SEGMENTS GIVE RISE TO THE BRACHIAL NERVE PLEXUS THAT SUPPLIES THE UPPER EXTREMITIES *related to arms* *gbc*

THE SECOND ENLARGEMENT IS AT THE LUMBO-SACRAL LEVEL FROM WHERE THE LUMBAR (L1-L4) AND SACRAL (L5-S3) PLEXUSES TAKE THEIR ORIGIN AND PROJECT TO THE LOWER EXTREMITIES TO SUPPLY THEM

NOTE, THAT THE CROSS-SECTIONAL PROFILE OF THE GREY MATTER IS HIGHLY CHARACTERISTIC FOR THE SEGMENT

Basics of Neurobiology: Spinal cord

SCHEMATIC ILLUSTRATION OF THE CROSS-SECTIONED SPINAL CORD



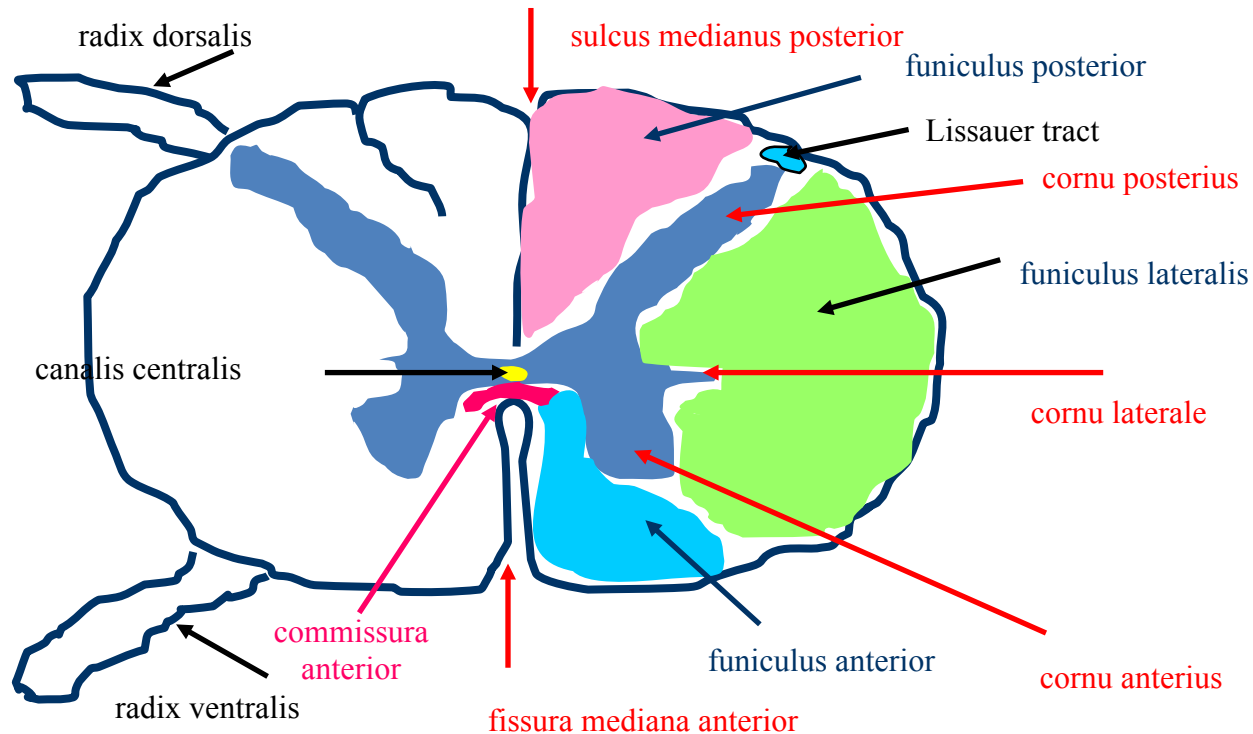

THE GRAY MATTER IS ORGANIZED INTO DORSAL, LATERAL AND VENTRAL HORNS. THE FIBER TRACTS OF THE WHITE MATTER RUN IN THE POSTERIOR, LATERAL AND ANTERIOR FUNICULI